



# CardioRisk Laboratories

At the Heart of Good Health

♥ DETECT  
♥ ASSESS  
♥ PREVENT

## CARDIORISK AAA SCREENING

Patient Name: CIESIELSKI, ELIZABETH Date: 03-27-2025

DOB: 11/06/2001 Sex: F

Referring Provider: AMY BASS

Vascular Technician: TIFANY DOUGLAS

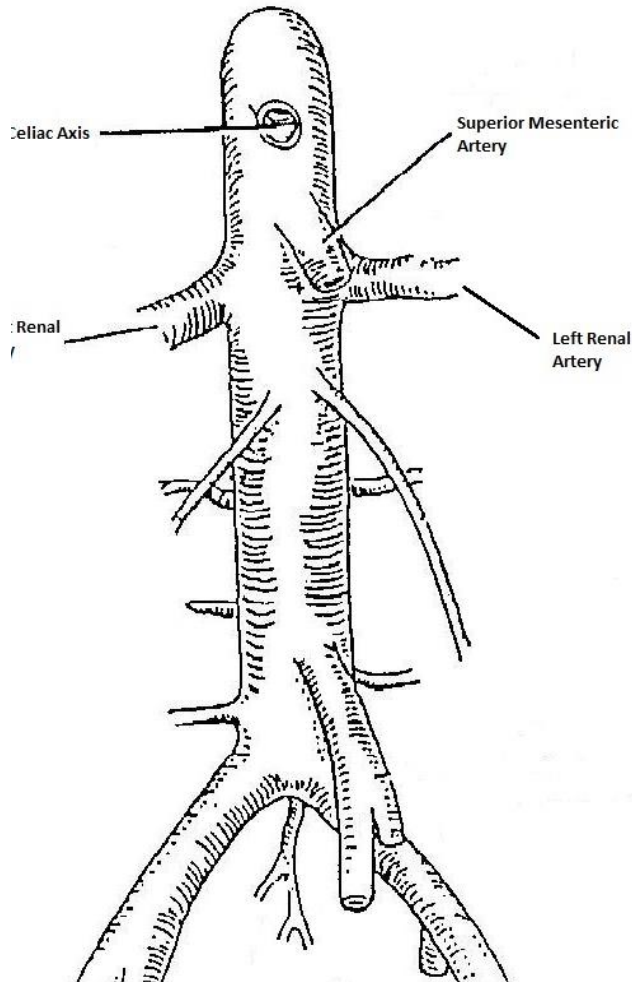

### Aorta Prox

1.5 cm Trans X 1.5 cm AP

### Aorta Mid

1.4 cm Trans X 1.5 cm AP

### Aorta Distal

1.4 cm Trans X 1.5 cm AP

Comments: No Abdominal Aortic Dilatation / Aneurysm was identified in the submitted images. No plaque was identified in the submitted images.

Early Detection of Cardio-Vascular Disease..."before it's too late"



